

**Dr. Angel Andonovski** became a dental has been working as a dental technician

## Injection moulding for a predictable aesthetic outcome.

By Dr. Angel Andonovski, North Macedonia

Extensive treatment planning can be time-consuming. However, this time is often saved at the actual execution of the treatment plan. Meanwhile, the aesthetic outcome will be more predictable and the total procedure is less stressful, as part of the treatment can be done outside the mouth, in absence of the patient.

A 35-year-old woman consulted the practice because she was dissatisfied with the appearance of her frontal teeth. At the clinical assessment old restorations with marginal discolouration, a devitalised, darkened tooth #11 with a noticeable crack on the incisal surface and rotations of the lateral incisors and right canine were found. (Fig. 1).

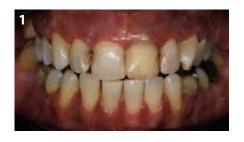

Figure 1: Pre-operative intraoral view. Old restorations, cracks and discolourations are

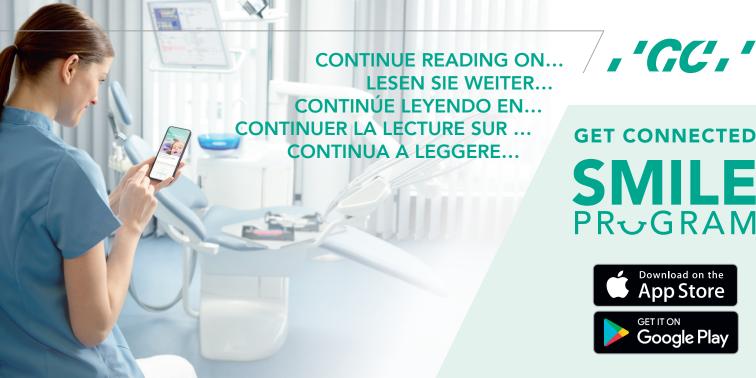



**GET CONNECTED** 

## **SMILE PR** GRAM



